

Assessment of nasopharyngeal airway volume in pediatric patients with adenoid hypertrophy by cone-beam computerized tomography.

Volumen de la vía aérea nasofaríngea en pacientes pediátricos con hipertrofia adenoidea: evaluación por tomografía computarizada de haz cónico.

Luis Cueva-Príncipe.¹ Pedro Ballona-Chambergo.¹ Carlos Alva-Cuneo.¹ Rafael Morales-Vadillo.¹

Affiliations: ¹Facultad de Odontología de la Universidad de San Martín de Porres (USMP), Lima, Perú.

Corresponding author: Luis Cueva-Príncipe, San Martín de Porres, Lima-31, Lima, Perú. E-mail: lcp23@hotmail.com

 Receipt:
 12/07/2018
 Revised:
 03/10/2018

 Acceptance:
 04/11/2018
 Online:
 08/05/2019

Cite as:

Cueva-Príncipe L, Ballona-Chambergo P, Alva-Cuneo C & Morales-Vadillo R. Assessment of nasopharyngeal airway volume in pediatric patients with adenoid hypertrophy by cone-beam computerized tomography.

J Oral Res 2019; 8(3):220-227. Doi:10.17126/joralres.2019.033

Abstract: Objective: Adenoid hypertrophy is a disease whose most serious effect is the obstruction of the nasopharyngeal airway, leading to severe dentoskeletal deformities. The aim of this study was to determine the volume of the nasopharynx in patients with different grades of adenoid hypertrophy. Materials and methods: A retrospective study was conducted. One hundred and twenty-five cone beam computed tomographies of 8 to 12-year-old pediatric patients, obtained from the 2014-2017 database of the School of Dentistry of Universidad de San Martin de Porres, were selected. Romexis 3.6.0 software (PlanMeca®, Finland) was used. In order to make a diagnosis and determine the grade of hypertrophy (Grade 1= healthy, Grade 2= mild, Grade 3= moderate and Grade 4= severe) quantitative and qualitative methods were used; grades 2, 3 and 4 were considered pathological. The same software was used to determine the volume of the nasopharynx. Results: Grade 1 hypertrophy was 44%, mild 36.8%, moderate 13.6% and severe 5.6%, accounting for a pathological adenoid hypertrophy prevalence of 56%. The mean volume of the nasopharynx was 4.985, 3.375, 2.154 and 0.944cm³ for grades 1, 2, 3 and 4, respectively. Conclusions: There is a high prevalence of pathological adenoid hypertrophy (56%). The volume of the nasopharynx decreases according to the severity of the adenoid hypertrophy.

Keywords: Hypertrophy; adenoids; nasopharynx; cone-beam computed tomography; child.

Resumen: Objetivo: La hipertrofia adenoidea es un una patología cuya repercusión más severa es la obstrucción de la vía aérea nasofaríngea, con graves consecuencias de malformaciones dento-esqueléticas. El objetivo del estudio fue determinar el volumen de la vía aérea nasofaríngea en pacientes con diferentes grados de hipertrofia adenoidea. Material y método: Se realizó un estudio retrospectivo, se seleccionaron 125 tomografías computarizadas de haz cónico de pacientes pediátricos de 8 a 12 años de edad obtenidas en la base de datos del 2014 al 2017 de la Facultad de Odontología de la Universidad de San Martín de Porres. Se utilizó el software Romexis 3.6.0 (PlanMeca®, Finlandia); para realizar el diagnóstico y determinar el grado de hipertrofia (Grado 1= sano, Grado 2=leve, Grado 3=moderado y Grado 4= severo) se utilizaron dos métodos, uno de evaluación cualitativa y otra cuantitativa; los grados 2, 3 y 4 fueron considerados como patológicos; para determinar el volumen de la vía aérea nasofaríngea se utilizaron las herramientas del mismo software. Resultados: La hipertrofia grado 1 estuvo constituida por el 44%, leve en el 36.8%, moderado en el 13.6% y severo en el 5.6%; constituyendo finalmente una prevalencia de hipertrofia adenoidea patológica del 56%. Las medias de los volúmenes de la vía aérea nasofaríngea fueron de 4.985, 3.375, 2.154 y 0.944 cm³ para los grados 1, 2, 3 y 4 respectivamente. Conclusión: Existe una alta prevalencia de hipertrofia adenoidea patológica (56%), el volumen de la vía aérea nasofaríngea tiende a disminuir conforme a la severidad de la hipertrofia adenoidea.

Palabras Clave: Adenoide; hipertrofia; nasofaringe; tomografía computarizada de haz cónico; niño.

INTRODUCTION.

The nasopharynx is an air-filled cavity that is part of the upper airway. It is surrounded by soft structures and abundant lymphoid tissue located in a greater amount in a structure called the adenoid, first described in 18681.² There is a normal increase in adenoid size during the process of growth and development; however, when adenoids enlarge excessively, known as adenoid hypertrophy, mechanical obstruction of airflow occurs. Adenoid hypertrophy affects 30.1%-81.1% pediatric patients aged between 2 and 15 years, after which the condition becomes milder.⁵

Obstruction at the nasopharynx level causes the child to develop compensatory mechanisms such as mouth breathing.^{6,7} This deleterious habit has serious effects including dentoskeletal deformity, characterized by the presence of adenoid facies (medical sign characterized by long, tired face with short upper lip and labial incompetence), maxillary hypoplasia, mandibular prognathism, narrowing of dental arches, severe dental crowding, tooth impaction, anterior open bite, sleep apnea (interrupted breathing during sleep), voice changes, and snoring, which is generally the main cause for a dental visit.^{6,7} Otolaryngologists are responsible for the diagnosis and treatment of adenoid hypertrophy, since many medical signs as well as a high grade of hypertrophy will determine the surgical treatment through adenoidectomy.^{3,8}

The gold standard test to diagnose adenoid hypertrophy is nasopharyngoscopy, which is performed to obtain a direct view of the entire parapharyngeal space.⁹⁻¹¹ The presence of hypertrophy and the grade of obstruction are in this way determined.¹⁰ 2D X-ray radiographs such as the projection of the parapharyngeal space and cephalometric radiographs have been used to assess adenoid growth.¹²⁻¹⁷ It should be considered, however, that the limitation of X-ray radiography is the two-dimension nature of these images which precludes assessing the real volume of nasopharynx.¹⁸

Cone-beam computed tomography (CBCT) is a technique characterized by obtaining real-scale images without superimposition, with low doses of radiation, a technique of easy access and low cost, compared to conventional computed tomography. It provides a better tridimensional assessment of hard-and-soft-tissue dental structures. Multiple software programs have been designed and developed to obtain better assessment tools. Tomography proved to be applicable to the evaluation of adenoid hypertrophy^{19,20} and to be the most sensitive and specific test, as much as nasopharingoscopy.²¹⁻²³

One of the most important factors to consider in a CBCT is the assessment of the nasopharynx permeability, since breathing difficulty is generated by a decrease in the volume of the airway. Studies have been carried out to find a reference range for volume measurements,^{24,25} finding differences among clinical history^{26,27} and the absence of these data in the different grades of adenoid hypertrophy.

The current production of more advanced software and tomography equipment makes it possible to obtain better images with the use of minimal radiation.²⁸ In this context of technological progress, it is now possible to use CBCT to grade adenoid hypertrophy, to determine the volume of the nasopharynx and to refer the patient when needed. This study aimed at determining the volume of the nasopharynx of patients 8 to 12 years old with different grades of adenoid hypertrophy through CBCT.

MATERIALS AND METHODS.

A retrospective, observational study was conducted to evaluate 125 tomography assessments of 8 to 12-year-old pediatric patients (77 females, 48 males), obtained from the database of the Oral and Maxillofacial Radiology Service of Universidad de San Martín de Porres, Lima, Peru, and acquired between 2014-2017. Among the many reasons for CBCT studies, the most frequent was assessing the location of impacted and extra teeth.

Tomography sections were obtained using Promax 3D Mid unit (PlanMeca[®], Helsinki, Finland) at values of 90Kv and 10mA and in an X-ray field size of 20x17cm². Collected data were assessed by two previously calibrated observers specialized in oral and maxillofacial radiology. Obtained ICC values were 0.090 and 0.909 for linear measurements and 0.981 for volume measurements of the nasopharynx. A perfect degree of agreement was registered for these evaluations.

Determination of the grade of adenoid hypertrophy

Romexis 3.6.0 software (Helsinki, Finland) was used to determine the grade of adenoid hypertrophy. The tomography images were placed in a replicable position, Assessment of nasopharyngeal airway volume in pediatric patients with adenoid hypertrophy by cone-beam computerized tomography. J Oral Res 2019;8(3):220-227. DOI: 10.17126/joralres.2019.033

taking into consideration the craniometric points of the anterior nasal spine (ANS), posterior nasal spine (PNS), frontonasal suture (nasion point) and a point at the level of the crista galli. Palatal and mid-sagittal planes were determined.

Four grades of adenoid hypertrophy described by Parikh *et al.*,¹⁰ were determined: Grade 1 (healthy), minimal or no increase in the adenoid tissue is shown, the tonsil may be occupying and generating a normal obstruction of 0-25%; Grade 2 (mild), adenoid tissue affecting torus tubarius, obstruction at the level of the choana of 25-50%; Grade 3 (moderate), adenoid tissue affecting torus tubarius and vomer mucosa, obstruction of 50 to 75%; Grade 4 (severe), nearly total obstruction, adenoid tissue touching the soft palate, obstruction greater than 75%. Grades 2, 3 and 4 were considered pathological. In order to determine the grade of hypertrophy in the tomography assessments, qualitative and quantitative evaluations were conducted.

A supplementary qualitative evaluation was based on the methodology used by Major *et al.*²⁰ The anatomic involvement and the potential grade of the adenoid hypertrophy were observed during the evaluation of the tomography assessment on multiplanar reconstructions. Quantitative evaluation was based on the methods described by Caylakli*et al.*,² Fujioka *et al.*,¹⁷ and Oh *et al.*,²³ to determine the A/N (AN) ratio.

The A value was obtained by measuring from the spheno-occipital synchondrosis at the cranial base to the most convex part of the growth of adenoid tissue. The N value was obtained by measuring from the spheno-occipital synchondrosis to PNS. The results of both evaluations. (Figure 1)

Determination of the volume of the nasopharynx

The same software was used with the "3D growing region" tool. The anatomic borders of the nasopharynx proposed by Oh *et al.*,²⁵ were used, which consisted of the anterior border to a plane perpendicular to the palatal plane at the level of the PNS, and the posterior and superior borders formed by the pharyngeal muscle mucosa. For the lower border, we included the extension of the palatal plane to the posterior border at the level of the pharyngeal muscle mucosa, which was proposed by Aboudara *et al.*²⁷ (Figure 2)

Figure 1. Measurement of A and N to determinate the A/N ratio using the Romexis 3.6.0 software (Helsinki, Finland). The figure shows an example of a patient with Grade 1 (healthy) hypertrophy and a patient with Grade 4 (severe) hypertrophy.

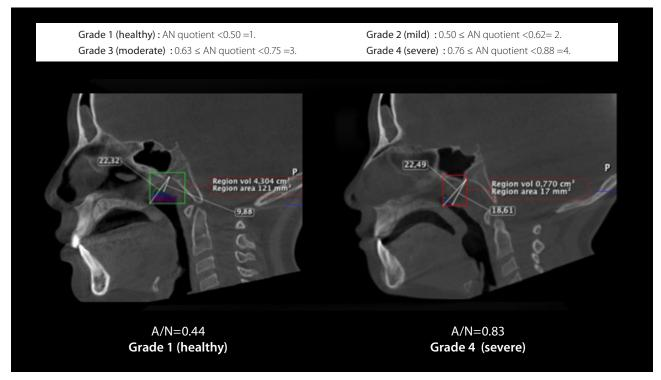

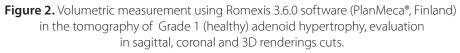

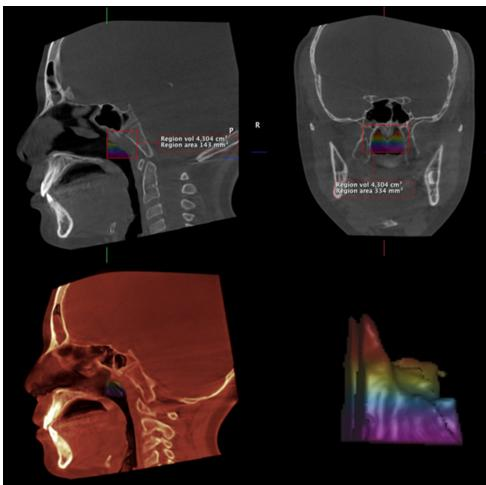

Figure 3. Boxplots of nasopharyngeal airway volume measured by cone beam computed tomography according to hypertrophy grade.

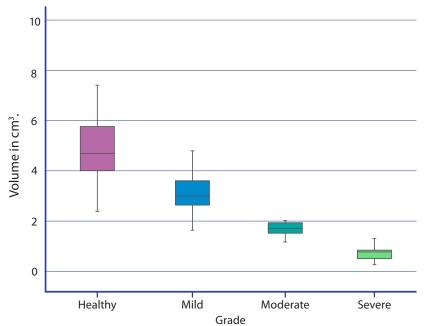

Figure 4. Boxplots of nasopharyngeal airway volume measured by cone beam computed tomography, according to age.

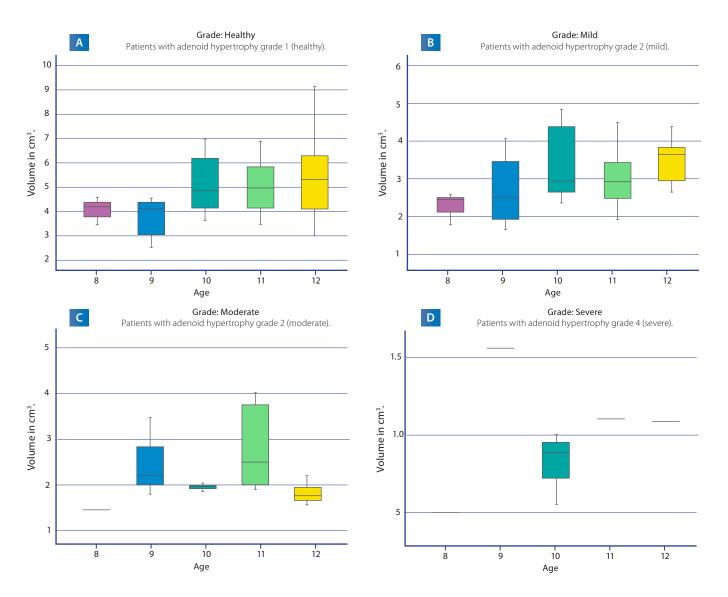

Table 1. Grade of adenoid hypertrophy as evaluated by cone beam computed tomography.

Grade	Frequency	Percentage
Healthy	55	44.0
Mild	46	36.8
Moderate	17	13.6
Severe	7	5.6
Total	125	100.0

RESULTS.

Descriptive statistics show a distribution of tomography assessments, whose frequency increases with age. The sample was composed of a higher percentage of tomography assessments of male patients (61.6%), while females accounted for 38.4%. The prevalence of pathological hypertrophy was 56%, including mild, moderate, and severe grades. (Table 1)

The mean volume of the nasopharynx was 3.68+-1.6cm³, regardless of the grade of adenoid hypertrophy. There were few cases with extreme low or high values.

The volume of the nasopharynx significantly decreases ISSN Online 0719-2479 - www.joralres.com © 2019 as the grade of adenoid hypertrophy increases (4.985cm³, standard deviation (SD) 1.293cm³ for grade 1; 3.375cm³ SD 0.846cm³ for grade 2; 2.154cm³ SD 0.789cm³ for grade 3; and 0.944cm³ SD 0.342cm³ for Grade 4). (Figure 3)

Nasopharynx volume values in patients with Grade 1 adenoid hypertrophy are quite homogeneous, regardless of sex (4.988cm³ SD of 1.123cm³ for males, and 4.980cm³ SD of 1.519cm³ for females).

These values slightly increase with age (from 2.421cm³ SD of 0.409cm³ at 8 years, to 3.754cm³ SD of 2.810 cm³ at 12 years), in contrast with volumetric values observed in grades 2, 3 and 4, which are very variable (Figure 4).

DISCUSSION.

Pathological adenoid hypertrophy is of primary importance for the dentist, because of the effects it may have at a dento-maxillary level, which could be irreversible particularly in adulthood considering the high cost of corrective treatments for patients; thus, it is essential to take into account the high prevalence of this pathology.

In the present study, a pathological adenoid hypertrophy prevalence of 56% was found. Pereira *et al.*,⁵ reported a prevalence range of 42% to 70% in their systematic review according to data published in studies whose sampling methodology was non-probabilistic, and 34% in randomized studies. A similar percentage of 52.3% was reported by Kidermann *et al.*,¹¹ who radiographically assessed 130 pediatric patients of 2 to 12 years with fiberoptic flexible nasal endoscopy.

Bitar *et al.*,²⁹ found an incidence of 57.7% of which 1.6% showed a choanal-type hypertrophy, which is similar to Grade 4 in this study. The slight difference may be due to the methodology used for Bitar *et al.*,²⁹ who based their prevalence study on radiographic analysis, not using the A/N ratio but the percentage of obstruction according to Jeans *et al.*⁸

Nasopharyngoscopy was only used in 12.2% of all cases, which could have led to many cases of severe hypertrophy to be considered moderate. Farid *et al.*,¹⁹ indicate that the incidence of adenoid hypertrophy can increase to 87% only if patients with mouth breathing are evaluated. Lira *et al.*,⁶ reported a reduction of nasopharyngeal and oropharyngeal airspace in their study which included 43 patients with anterior open bite, they also considered the

strong association with adenoid hypertrophy.

However, the limitation was that airspaces were evaluated on lateral radiographs; Feres *et al.*,³⁰ found a relationship between the presence of adenoid hypertrophy with skeletal malocclusion II and mandibular hyperdivergence. Contrasting with these results, this study did not connect the presence of dentoskeletal deformities or clinical symptomatology with adenoid hypertrophy; volumetric measurement of the nasopharynx has an equal importance when determining adenoid hypertrophy, in this regard there are no data that assess that relation, thus it is still considered subject of future studies.

The grade of adenoid hypertrophy has been reported by Parikh *et al.*,¹⁰ who defines 4 Grades: Grade 1 (healthy) as a normal hypertrophy, Grade 2 (mild), Grade 3 (moderate), and Grade 4 (severe). Bravo *et al.*,¹² only define as pathological adenoid hypertrophy Grades 3 and 4, as these are mainly associated symptoms. However, this study also considers Grade 2 (mild) within pathological hypertrophy by considering volumetric decrease of the nasopharynx as a real cause of mouth breathing, and that there is already a significant decrease in grade 2 in comparison with a normal permeable airway (from 4.985+-0.846 to 3.375+-0.789cm³).

Major *et al.*,²⁰ reported a sensibility of 88% and a specificity of 93% for CBCT, as an assessment technique for the four grades of adenoid hypertrophy, compared with nasopharyngoscopy. Its main assessment was qualitative based on the exploration of the tomography studies and considering the anatomical implications of the original classification of Parikh *et al.*¹⁰

Similarly, Pachêco-Pereira *et al.*,²¹ report a reliability of more than 80% in the hypertrophy diagnosis by oral and maxillofacial radiologists; nonetheless, diagnostic precision considerably decreases when other specialists in dentistry, such as orthodontists, assess tomographic images (ICC=0.39; range of ICC of 0.00-0.74). The methodology was applied in this study included a supplementary qualitative evaluation, which in contrast quantitative evaluation alone, calls for greater training and experience of the specialists who visualize and evaluate the tomography sections.

Application of the A/N ratio, as conducted by Fujioka *et al.*,⁷ to determine the presence of adenoid

hypertrophy, has been well established. First, a validation of the method was conducted by Caylakli *et al.*,² in cephalometric radiographs, where a positive relation between A/N values and data obtained from nasopharyngoscopy (r=0.511; p<0.001) was found. Subsequently, Feres *et al.*,¹⁶ determined that the A/N ratio has the best correlation (from all described methods) with nasopharyngoscopy (R² of 0.971). Finally, Oh *et al.*,²³ validated the A/N ratio at a tomographic level for four grades of adenoid hypertrophy. Because of this data, the present study also applied the A/N ratio, considering it reliable, reproducible and of easy application for the specialists who evaluate CBCTs.

As for volumetric measures of the nasopharyx, there are disagreements in published data; Oh *et al.*,²⁵ in a study in which 60 patients were assessed, reported a mean of 2.954+-2.122cm³ for a normal nasopharynx volume, even though there are slight differences between volumes according to patients'skeletal pattern I, II, or III. These variations are not statistically significant. Based on these results, this research did not conduct any exclusion of patients on the basis of their skeletal patron; for Pachêco-Pereira *et al.*,²⁶ a normal volume of the nasopharynx is 6.990+-2.845cm³; while Aboudara *et al.*,²⁷ considers a normal mean of 3.667+-1.414cm³.

The present study reports a mean of 4.985cm³+-1.293cm³. The main reason of disagreement lies in how authors consider the borders of the nasopharynx, not reaching a consensus for the lower or upper borders.

For Oh *et al.*,²³ the lower border must be a plane drawn from PNE to the first cervical vertebra, while for Pachêco-Pereira *et al.*,²⁶ the lower border is parallel to the Frankfurt plane passing the uvula and other planes at basion level

REFERENCES.

1. Fakhry N, Rossi M, Reyre A. Anatomía descriptiva, radiológica y endoscópica de la faringe. EMC - Otorrinolaringol. 2014;43(3):1–15

4. Retcheski A, Silva N, Leite F, Nouer P. Reliability of adenoid

and C1. This study used the lower border formed by the extension of the palatal plane to the posterior edge of pharyngeal muscle mucosa, as suggested by Aboudara *et al.*²⁷ As such we used this methodology as it is considered easy to reproduce and has less variation, and the Romexis software makes it possible to delimit it, without the need of an external design program.

CONCLUSION.

Adenoid hypertrophy is a pathology of high prevalence. The use of CBCT in the diagnosis of adenoid hypertrophy and in the determination of its grade is reliable. It is an alternative to nasopharyngoscopy, taking into account that it is a non-invasive procedure. The A/N ratio together with a qualitative tomographic evaluation, are effective methods for the determination of adenoid hypertrophy grades. CBCT together with the Romexis 3.6.0 software tools, can quantify nasopharynx volume, considering the borders described in this publication, avoiding the use of more complex external programs.

Conflict of interests: The authors declare no conflicts of interest.

Ethics approval: Approved by the Research Review Committee No. 028-2017 (10/19/2017) and by the Research Ethics Committee No. 007-2017 (24/10/2017), of the Facultad de Odontología de la Universidad de San Martín de Porres.

Funding: None.

Authors' contributions: All authors contributed at different stages of the project, all rea authors read and approved the final manuscript Acknowledgements: None.

hypertrophy diagnosis by cephalometric radiography. RGO - Rev Gaúcha Odontol. 2014;62(3):275–80.

^{2.} Caylakli F, Hizal E, Yilmaz I, Yilmazer C. Correlation between adenoid-nasopharynx ratio and endoscopic examination of adenoid hypertrophy: a blind, prospective clinical study. Int J Pediatr Otorhinolaryngol. 2009;73(11):1532–5.

^{3.} De Araújo S, De Queiroz S, Elias E, Rodrigues I. Radiographic evaluation of adenoidal size in children: methods of measurement and parameters of normality. Radiol Bras. 2004;37(6):445–8.

^{5.} Pereira L, Monyror J, Almeida FT, Almeida FR, Guerra E, Flores-Mir C, Pachêco-Pereira C. Prevalence of adenoid hypertrophy: A systematic review and meta-analysis. Sleep Med Rev. 2017;38:101–12.

^{6.} Sá de Lira A, De Moraes A, Prado S, Gomes, Regina S. Adenoid hypertrophy and open bite. Braz J Oral Sci. 2011;10(1):17–21.

^{7.} Garcia G. Respiración bucal diagnóstico y tratamiento ortodóntico interceptivo como parte del tratamiento multidisciplinario. Rev Lat Ortodoncia y Odontopediatría.

2011;18:1-10.

8. Jeans WD, Fernando DC, Maw AR. How should adenoidal enlargement be measured? A radiological study based on interobserver agreement. Clin Radiol. 1981;32(3):337–40.

9. Major MP, Saltaji H, El-Hakim H, Witmans M, Major P, Flores-Mir C. The accuracy of diagnostic tests for adenoid hypertrophy: a systematic review. J Am Dent Assoc. 2014;145(3):247–54.

10. Parikh SR, Coronel M, Lee JJ, Brown SM. Validation of a new grading system for endoscopic examination of adenoid hypertrophy. Otolaryngol-Head Neck Surg Off J Am Acad Otolaryngol-Head Neck Surg. 2006;135(5):684–7.

11. Kindermann C, Roithmann R, Lubianca J. Sensitivity and specificity of nasal flexible fiberoptic endoscopy in the diagnosis of adenoid hypertrophy in children. Int J Pediatr Otorhinolaryngol. 2008;72(1):63–7.

12. Bravo G, Ysunza A, Arrieta J, Pamplona MC. Videonasopharyngoscopy is useful for identifying children with Pierre Robin sequence and severe obstructive sleep apnea. Int J Pediatr Otorhinolaryngol. 2005;69(1):27–33.

13. Major MP, Flores-Mir C, Major PW. Assessment of lateral cephalometric diagnosis of adenoid hypertrophy and posterior upper airway obstruction: a systematic review. Am J Orthod Dentofacial Orthop. 2006;130(6):700–8.

14. Johannesson S. Roentgenologic investigation of the nasopharyngeal tonsil in children of different ages. Acta Radiol Diagn Stockh. 1968;7:299–304.

15. Vogler R, Li F, Pilgram T. Age-specific size of the normal adenoid pad on magnetic resonance imaging. Clin Otolaryngol. 2000;25:392–5.

16. Feres M, Hermann J, Sallum A, Pignatari S. Radiographic adenoid evaluation: proposal of an objective parameter. Radiol Bras [Revista en internet]. 2014 abril [citado el 07 de setiembre de 2018];47(2):79–83. Disponible en: https://www.ncbi.nlm.nih. gov/pmc/articles/PMC4337152/

17. Fujioka M, Young L, Girdany B. Radiographic evaluation of adenoidal size in children: adenoidal-nasopharyngeal ratio. Am J Roentgenol [Revista en internet]. 1979 setiembre [citado el 07 de setiembre de 2018];133(3):401–4. Disponible en: https://www. ajronline.org/doi/abs/10.2214/ajr.133.3.401

18. Eslami E, Katz ES, Baghdady M, Abramovitch K, Masoud MI. Are three-dimensional airway evaluations obtained through computed and cone-beam computed tomography scans predictable from lateral cephalograms? A systematic review of evidence. Angle Orthod. 2017;87(1):159–67.

19. Farid M, Metwalli N. Computed tomographic evaluation of mouth breathers among paediatric patients. Dento Maxillo Facial Radiol. 2010;39(1):1–10.

20. Major MP, Witmans M, El-Hakim H, Major PW, Flores-Mir C. Agreement between cone-beam computed tomography and nasj6oendoscopy evaluations of adenoid hypertrophy. Am J Orthod Dentofac Orthop. 2014 ;146(4):451–9.

 Pachêco-Pereira C, Alsufyani NA, Major MP, Flores-Mir C. Accuracy and reliability of oral maxillofacial radiologists when evaluating cone-beam computed tomography imaging for adenoid hypertrophy screening: a comparison with nasopharyngoscopy. Oral Surg Oral Med Oral Pathol Oral Radiol. 2016;121(6):e168–74.
 Pachêco-Pereira C, Alsufyani NA, Major M, Heo G, Flores-Mir C. Accuracy and reliability of orthodontists using conebeam computerized tomography for assessment of adenoid hypertrophy. Am J Orthod Dentofac Orthop. 2016;150(5):782–8.
 Oh KM, Kim M-A, Youn J-K, Cho H-J, Park Y-H. Three-dimensional evaluation of the relationship between nasopharyngeal airway shape and adenoid size in children. Korean J Orthod. 2013;43(4):160–7.

24. Tso HH, Lee JS, Huang JC, Maki K, Hatcher D, Miller AJ. Evaluation of the human airway using cone-beam computerized tomography. Oral Surg Oral Med Oral Pathol Oral Radiol Endod. 2009;108(5):768–76.

25. Oh KM, Hong JS, Kim YJ, Cevidanes LSH, Park YH. Three-dimensional analysis of pharyngeal airway form in children with anteroposterior facial patterns. Angle Orthod. 2011;81(6):1075–82.

26. Pachêco-Pereira C, Alsufyani N, Major M, Palomino-Gómez S, Pereira JR, Flores-Mir C. Correlation and reliability of cone-beam computed tomography nasopharyngeal volumetric and area measurements as determined by commercial software against nasopharyngoscopy-supported diagnosis of adenoid hypertrophy. Am J Orthod Dentofac Orthop. 2017;152(1):92–103. 27. Aboudara C, Nielsen I, Huang JC, Maki K, Miller AJ, Hatcher D. Comparison of airway space with conventional lateral headfilms and 3-dimensional reconstruction from cone-beam computed tomography. Am J Orthod Dentofac Orthop.2009;135(4):468–79.

28. EzEldeen M, Stratis A, Coucke W, Codari M, Politis C, Jacobs R. As Low Dose as Sufficient Quality: Optimization of Cone-beam Computed Tomographic Scanning Protocol for Tooth Autotransplantation Planning and Follow-up in Children. J Endod. 2017;43(2):210–7.

29. Bitar M, Birjawi G, Youssef M, Fuleihan N. How frequent is adenoid obstruction? Impact on the diagnostic approach. Pediatr Int. 2009;51(4):478–83.

30. Feres M, Muniz T, De Andrade S, Lemos M, Pignatari S. Craniofacial skeletal pattern: is it really correlated with the degree of adenoid obstruction? Dent Press J Orthod. 2015;20(4):68–75.